

Diabetic Foot Ulcer + Osteomyelitis

93 year old female. **Inpatient 3 months** for open lesion/ left foot diabetic (Type II) ulcer with osteomyelitis; venous + arterial insufficiency, varicose veins, edema, non-weight bearing; **outpatient 7 months**; Prior treatments: Triad, Combiderm, **NPWT 2 ½ months**, Antibiotics Cipro + Clindamycin.

On week 8 of EpiFLO Therapy, wound bed **restored to surface of surrounding tissues**; resolution of associated osteomyelitis.

Week 0: 2 x 1.5 cm
Depth: 5 mm



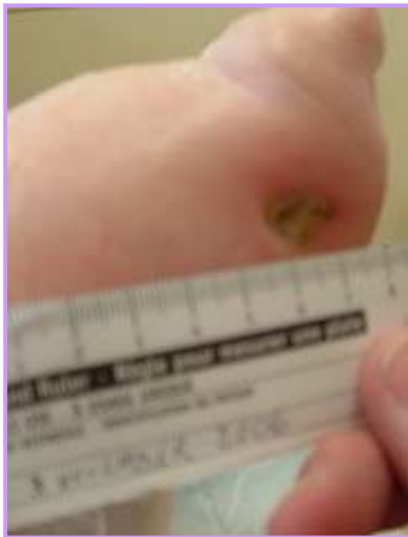

EpiFLO Installed



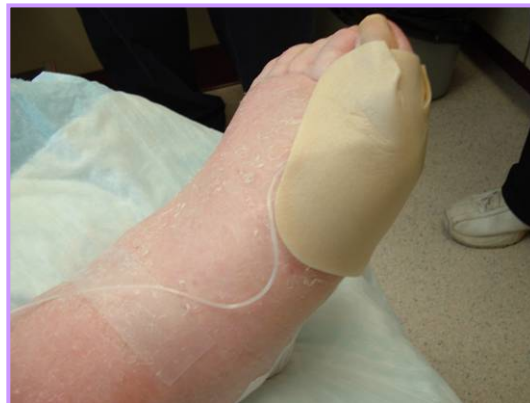

Week 8: healed, <0.5 x < 0.5 cm with epithelialization; Depth: 0 mm

